

## Perianal skin peeling - an important clinical pointer toward *Kawasaki disease*

Pandiarajan Vignesh, Surjit Singh

A 10-month-old boy presented with a high-grade fever for 4 days. He also had bilateral, firm, tender anterior cervical node enlargement that was more prominent on the right side (Figure 1). No other lymph node groups were enlarged. Dryness, fissuring, and redness of the lips were noted at the time of admission. Skin desquamation with erythema was also noted in the perianal area (Figure 2), and hence, Kawasaki disease (KD) was considered a strong clinical possibility. There was no evidence of redness of the eyes, rash, erythema of the oral mucosa, or edema of the extremities. His blood count tests revealed leukocytosis ( $34.8 \times 10^9$  cells/L) with neutrophilic predominance (56% polymorphs), anemia (hemoglobin, 79 g/L), and platelet counts of  $106 \times 10^9$  cells/L. Erythrocyte sedimentation rate (ESR) was 32 mm (1<sup>st</sup> hour) and C-reactive protein was 179.2 mg/L. Serum albumin was 2.3 g/dL. Echocardiography showed brightness of the left main coronary and left anterior descending arteries. There was, however, no dilatation. Blood cultures were sterile and anti-streptolysin O titers were normal. Intravenous immunoglobulin (IVIg) (Meglob; Synergy Diagnostics Pvt Ltd, Thane, Maharashtra, India) at 2g/kg infusion and aspirin at 50 mg/kg/day were initiated 5 days after onset. There was prompt defervescence of fever following IVIg therapy. Serial blood counts revealed progressive rise in platelet counts ( $251 \times 10^9$  cells/L and  $778 \times 10^9$  cells/L on days 8 and 11 of illness, respectively). The baby subsequently developed periungual peeling over the fingers on day 10 of illness.

The American Heart Association (AHA) epidemiological definition for KD requires the presence of fever for at least 5 days and the presence of four of the following five clinical features: extremity changes, exanthematous rash, bulbar conjunctival injection, cervical adenopathy, and changes in lips and oral cavity (1). Apart from fever, the child had only three clinical features of the AHA Criteria for KD, namely anterior cervical adenopathy, lip changes, and periungual peeling at the subacute phase. As per the evaluation of suspected incomplete KD, the index child had additional features such as perianal peeling, coronary artery abnormalities in the echocardiogram, CRP of  $\geq 3$  mg/L, and ESR of  $\geq 40$  mm/h (1). Supplemental laboratory features for KD in the child were leukocytosis, anemia, elevation in platelet counts  $\geq 450,000/\text{mm}^3$  after 7



Cite this article as: Vignesh P, Singh S. Perianal skin peeling - an important clinical pointer toward Kawasaki disease. Eur J Rheumatol 2017; 4: DOI: 10.5152/eurjrheum.2017.17010

Allergy Immunology Unit, Department of Pediatrics, Advanced Pediatrics Centre, Postgraduate Institute of Medical Education and Research, Chandigarh, India

*Address for Correspondence:*

Surjit Singh, Allergy Immunology Unit, Department of Pediatrics, Advanced Pediatrics Centre, Postgraduate Institute of Medical Education and Research, Chandigarh, India

E-mail: surjitsinghpgi@rediffmail.com

Submitted: 11 January 2017

Accepted: 10 March 2017

Available Online Date: 29 August 2017

©Copyright by 2017 Medical Research and Education Association - Available online at [www.eurjrheumatol.org](http://www.eurjrheumatol.org).



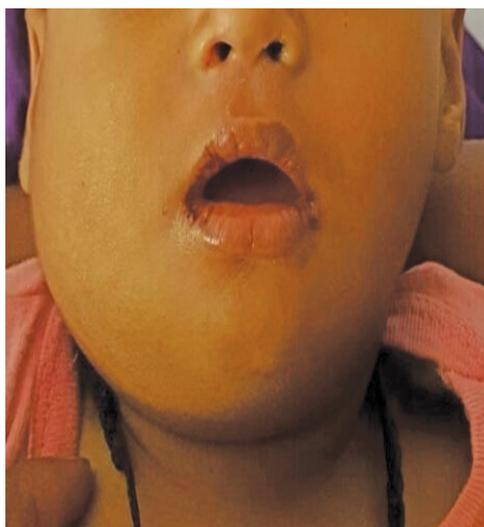

**Figure 1.** Cervical adenopathy in the child with Kawasaki disease (right > left)



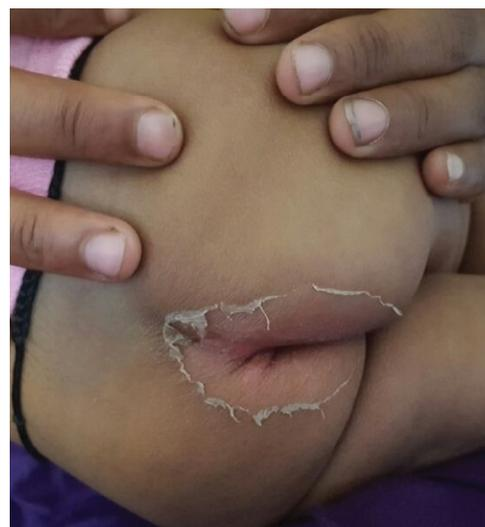

**Figure 2.** Circumferential perianal peeling with erythema noted in the perianal region in the index child

days, and hypoalbuminemia (1). Moreover, the clinical course of the illness with the development of typical periungual peeling and progressive rise in platelet counts observed in the subacute phase of illness strongly suggests KD (1). Incomplete presentation of KD is well known in infants and carries a high risk of coronary artery abnormalities (2).

Perineal desquamation, a key clinical feature of KD, can be easily overlooked in the clinical evaluation of febrile children, unless meticulously looked for (3). Perineal or perianal peeling may be noted as early as the 6<sup>th</sup> day of fever and occurs much earlier than the periungual peeling. The mechanism for desquamation in KD is not completely understood. Release of toxins or superantigens and excess cytokine production by the immune cells in the skin are some of the proposed hypotheses for the skin peeling (4). Perineal skin peeling is not a part

of the AHA clinical criteria for the diagnosis of KD (1). Although differential diagnoses for fever and cervical adenopathy are many, perianal desquamation seen in the index child was a strong clinical indicator of KD and enabled us to promptly initiate IVIg (1). This report highlights the importance of perianal examination of a febrile child, in whom KD, an important medium vessel vasculitis that requires timely management, is suspected.

**Peer-review:** Externally peer-reviewed.

**Author Contributions:** Case Management - P.V., S.S.; Writing manuscript - P.V.; Critical Review and Final Approval - S.S.

**Conflict of Interest:** No conflict of interest was declared by the authors.

**Financial Disclosure:** The authors declared that this study has received no financial support.

## References

1. Newburger JW, Takahashi M, Gerber MA, Gewitz MH, Tani LY, Burns JC, et al. Diagnosis, treatment, and long-term management of Kawasaki disease: a statement for health professionals from the Committee on Rheumatic Fever, Endocarditis and Kawasaki Disease, Council on Cardiovascular Disease in the Young, American Heart Association. *Circulation* 2004; 110: 2747-71. [[CrossRef](#)]
2. Ha KS, Jang G, Lee J, Lee K, Hong Y, Son C, et al. Incomplete clinical manifestation as a risk factor for coronary artery abnormalities in Kawasaki disease: a meta-analysis. *Eur J Pediatr* 2013; 172: 343-9. [[CrossRef](#)]
3. Barone SR, Pontrelli LR, Krilov LR. The differentiation of classic Kawasaki disease, atypical Kawasaki disease, and acute adenoviral infection: use of clinical features and a rapid direct fluorescent antigen test. *Arch Pediatr Adolesc Med* 2000; 154: 453-6. [[CrossRef](#)]
4. Michie C, Kinsler V, Tulloh R, Davidson S. Recurrent skin peeling following Kawasaki disease. *Arch Dis Child* 2000; 83: 353-5. [[CrossRef](#)]